ECG EXERCISES

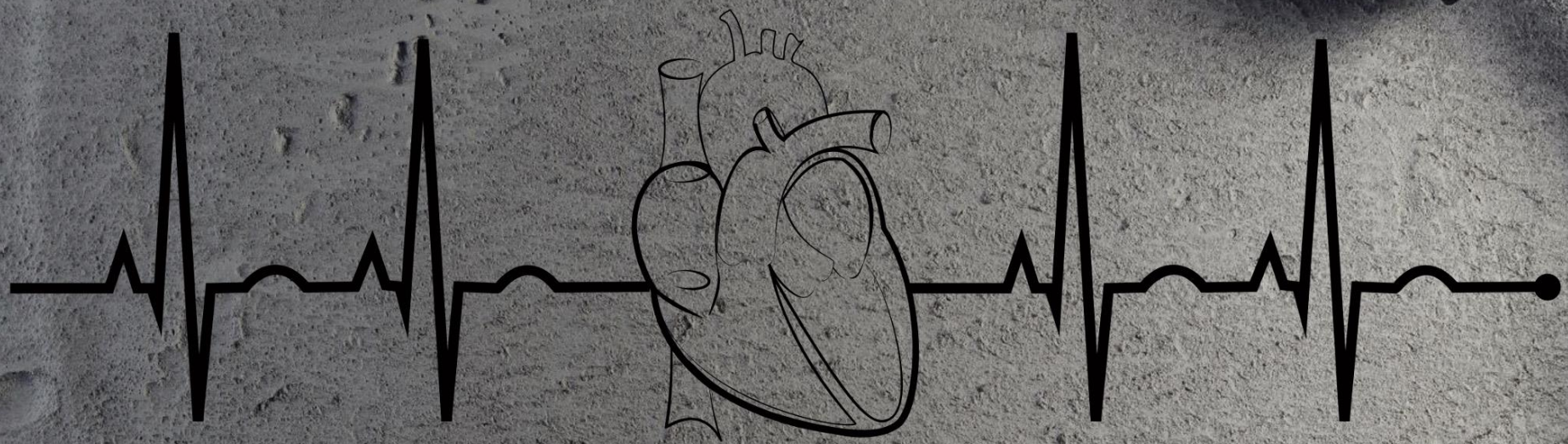

ECG Exercise Nr. 27

What is the Diagnosis?

https://www.arasharya.de/ecg-exercises/

Medizinische Fakultät
der Martin-Luther-Universität
Halle-Wittenberg
UKH
Universitätsklinikum
Halle (Saale)

Introduction

- 57-year-old man was referred with diagnosis of acute MI and decreased consciousness level.
- Echocardiography showed normal RV and LV sizes and function.
- Brain CT: normal
- **What is your Diagnosis?**

https://www.arasharya.de/ecg-exercises/

Courtesy of Dr. Adrian Kirsten

Baseline ECG 19.09.22 18:55 pm

https://www.arasharya.de/ecg-exercises/

Baseline ECG 19.09.2022 10:10 pm

https://www.arasharya.de/ecg-exercises/

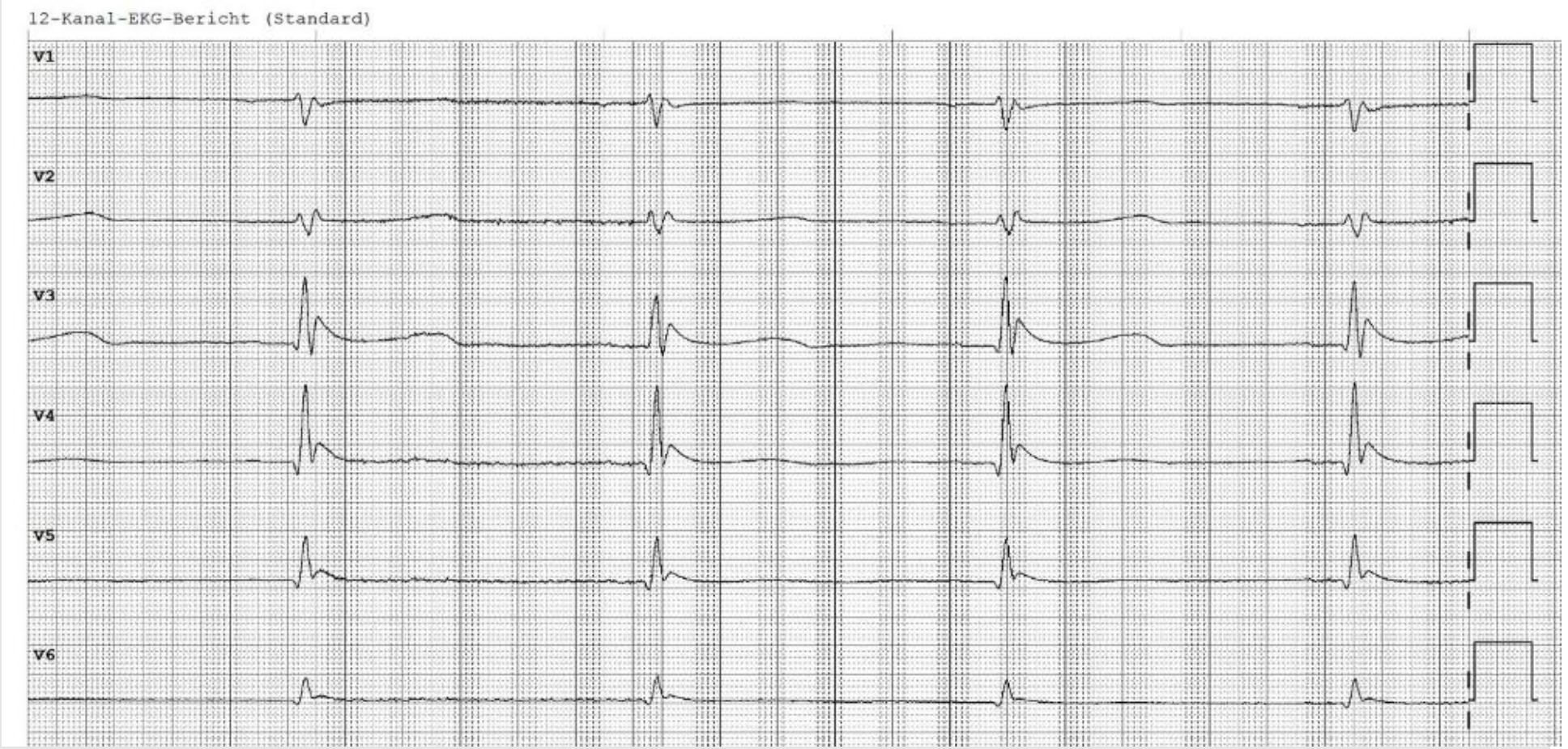

Baseline ECG 19.09.2022 10:10 pm

https://www.arasharya.de/ecg-exercises/

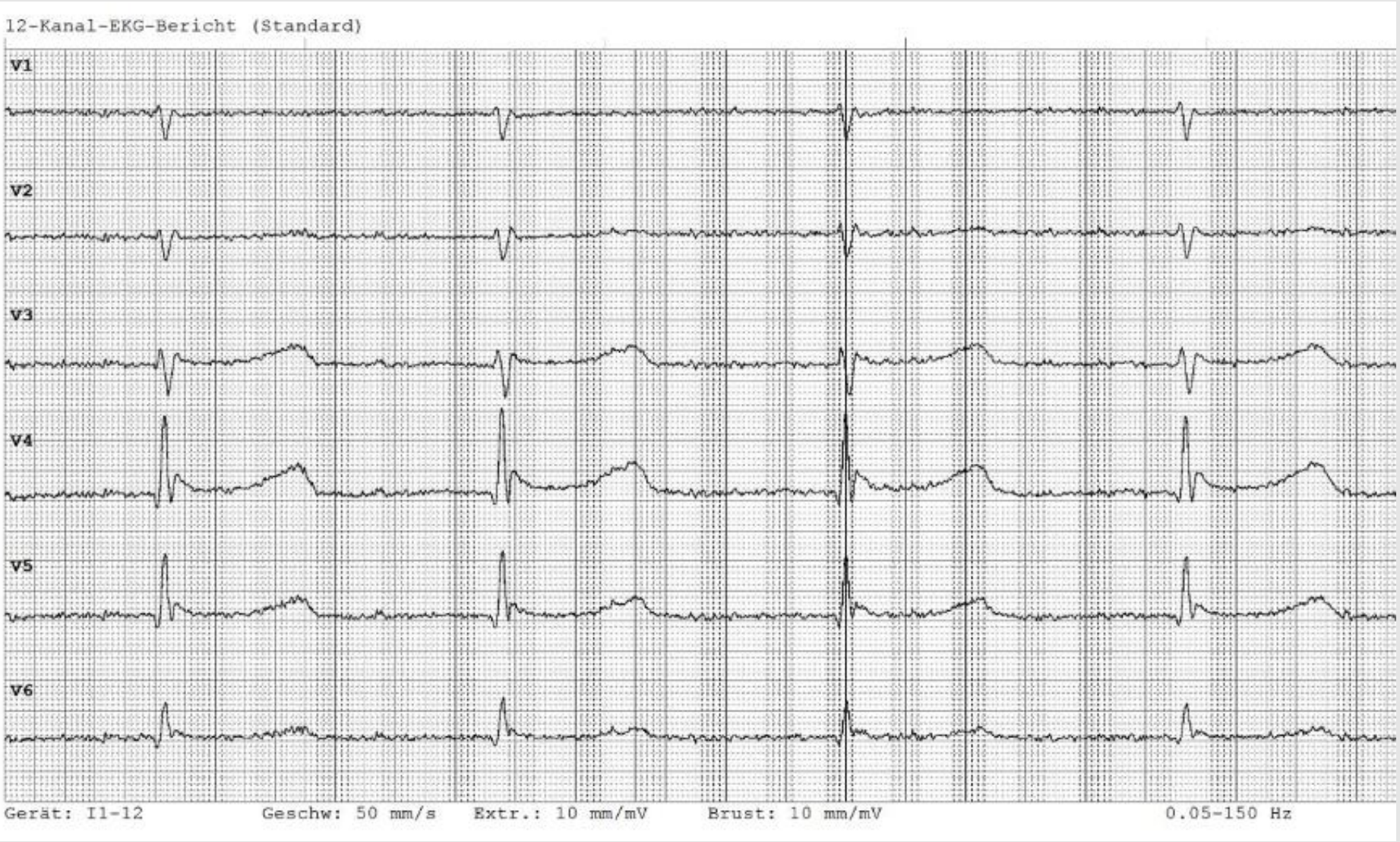

Baseline ECG 20.09.2022 05:02 am

https://www.arasharya.de/ecg-exercises/

The detailed answer will be uploaded next week

https://www.arasharya.com

https://www.youtube.com/user/arasharya/

https://twitter.com/ArashArya_EP