Chest pain after pacemaker implantation

What is the diagnosis?

ARYA EP TALKS

Introduction:

- 84-year-old female patient
- Pacemaker implantation in another centre
- Admitted to ER due to chest pain after implantation
- What is the diagnosis?

What is the diagnosis?

Answer: next page

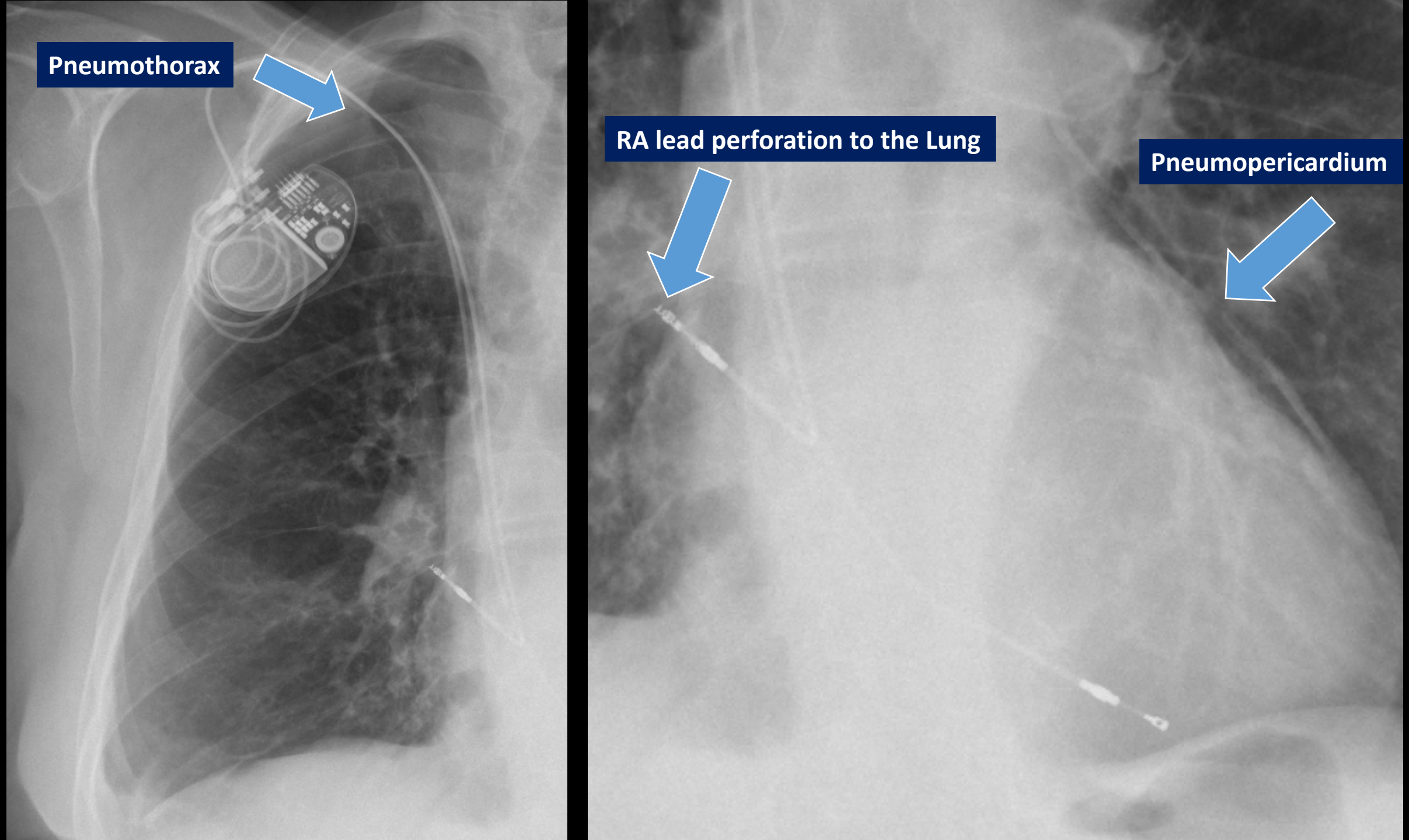
Pneumothorax
RA lead perforation to the Lung
Pneumopericardium

Suggested Reading:

Contralateral pneumothorax and pneumopericardium after dual-chamber pacemaker implantation: Mechanism, diagnosis, and treatment

Teerapat Nantsupawat, MD,* Jian-Ming Li, MD, PhD,† David G. Benditt, MD,* Selcuk Adabag, MD, MSc†

*From the *Division of Cardiology, University of Minnesota, Minneapolis, Minnesota, and †Division of Cardiology, Minneapolis VA Medical Center, Minneapolis, Minnesota.*

Heart Rhythm Case Reports 2018;4:256–259

This Presentation and its contents are copyright of Arash Arya
© Arash Arya 2020. All rights reserved.

Any redistribution or reproduction of part or all the contents in any form is prohibited other than the following:
(1) you may print or download to a local hard disk extracts for your personal and non-commercial use only
(2) you may copy the content to individual third parties for their personal use, but only if you acknowledge the website as the source of the material

You may not, except with our express written permission, distribute or commercially exploit the content. Nor may you transmit it or store it in any other website or other form of electronic retrieval system.