



EP Case Presentation

Arash Arya

Download available at: www.arasharya.com



**This Presentation and its contents are copyright of Arash Arya
© Arash Arya 2020. All rights reserved.**

Any redistribution or reproduction of part or all the contents in any form is prohibited other than the following:

- (1) you may print or download to a local hard disk extracts for your personal and non-commercial use only
- (2) you may copy the content to individual third parties for their personal use, but only if you acknowledge the website as the source of the material

You may not, except with our express written permission, distribute or commercially exploit the content. Nor may you transmit it or store it in any other website or other form of electronic retrieval system.

Introduction:

- 45-year-old male patient
- Referred due to Dizziness/Presyncope
- Admitted with the diagnosis of binodal dysfunction







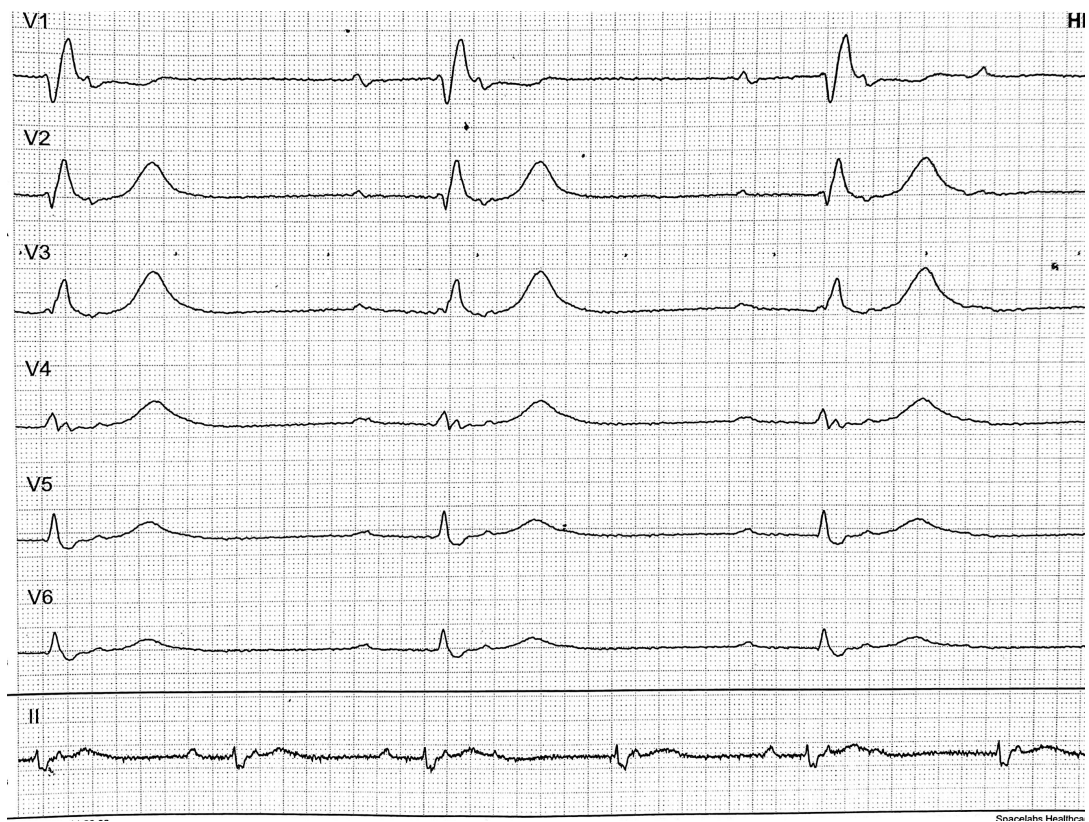

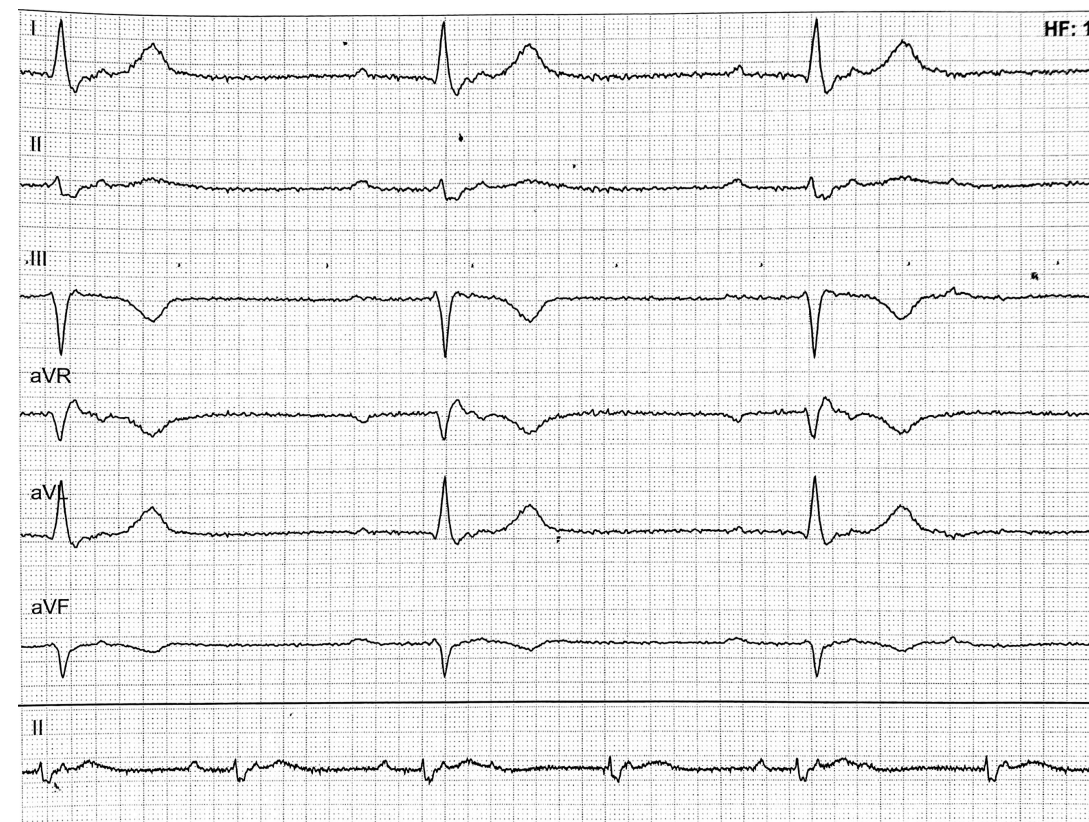

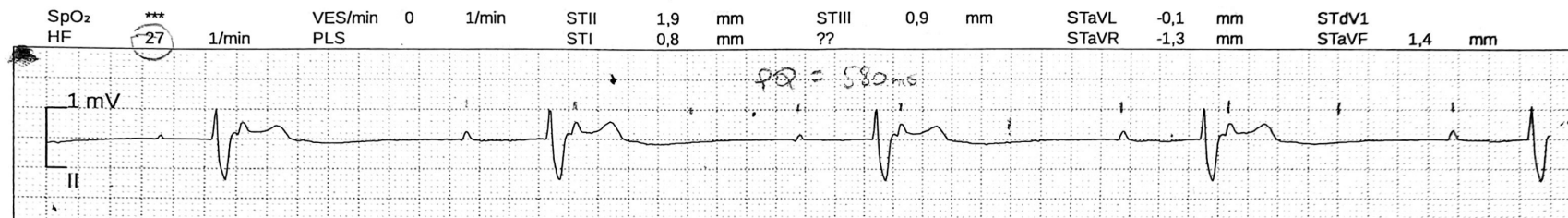

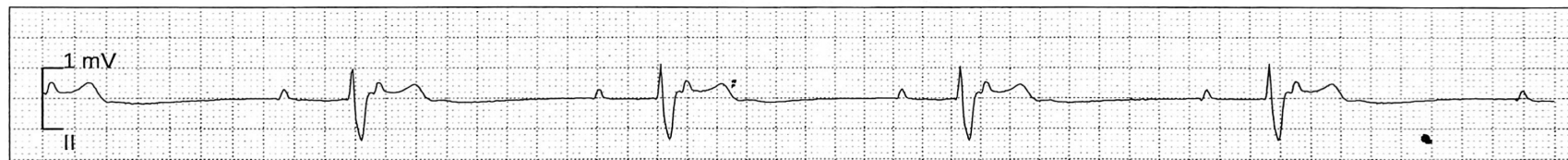

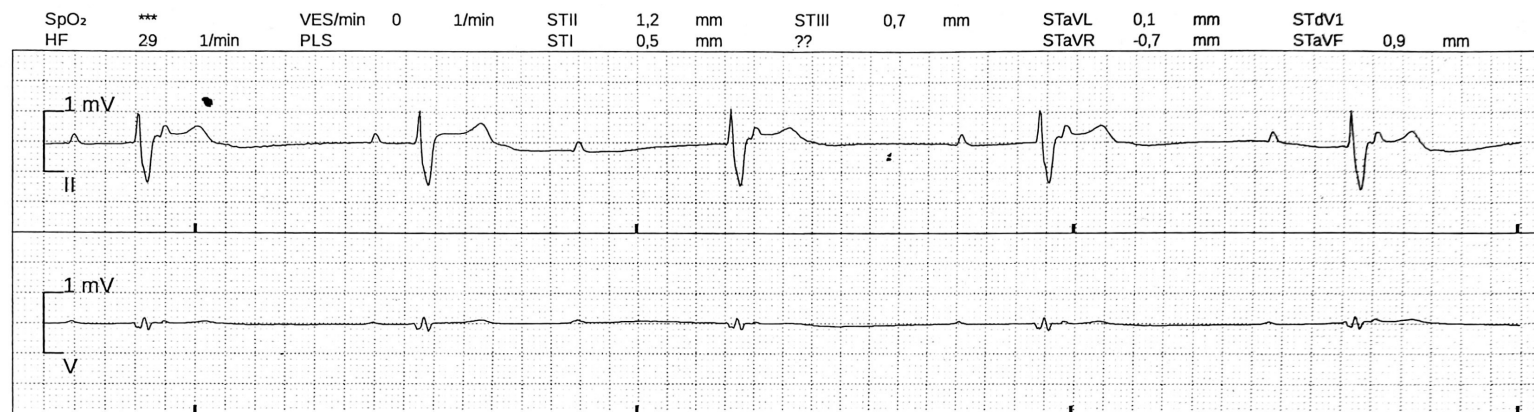

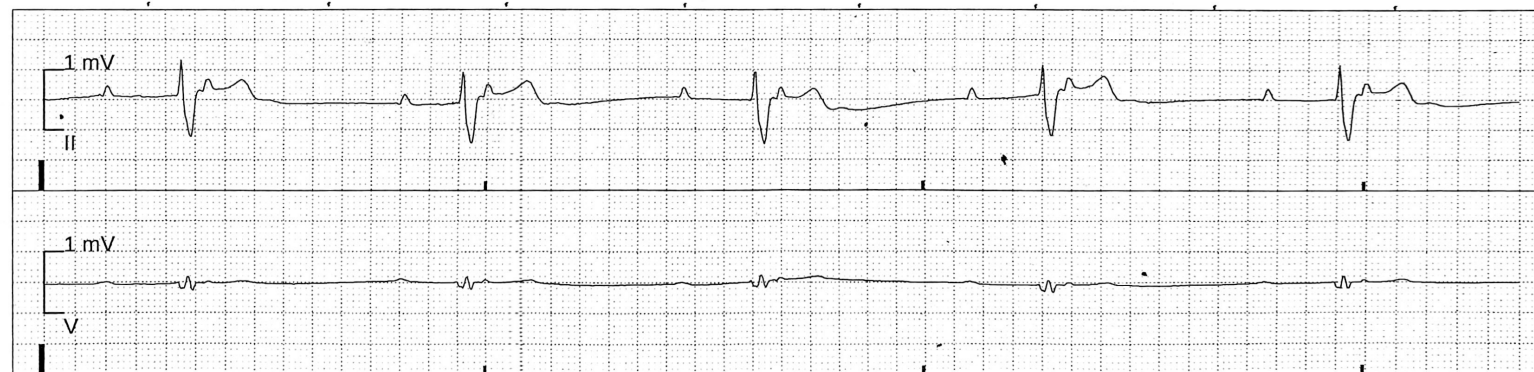

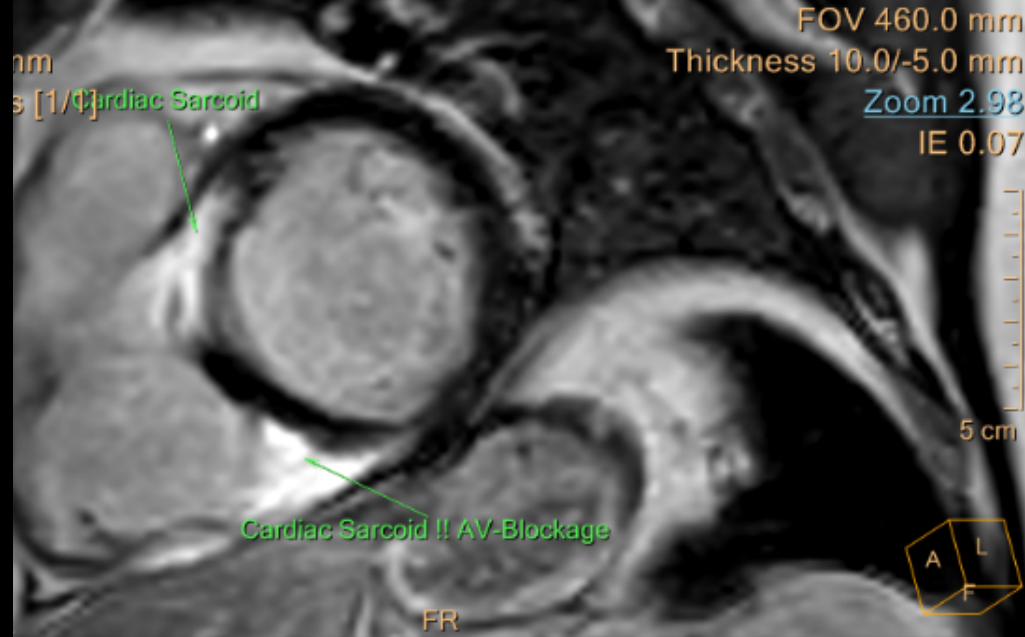

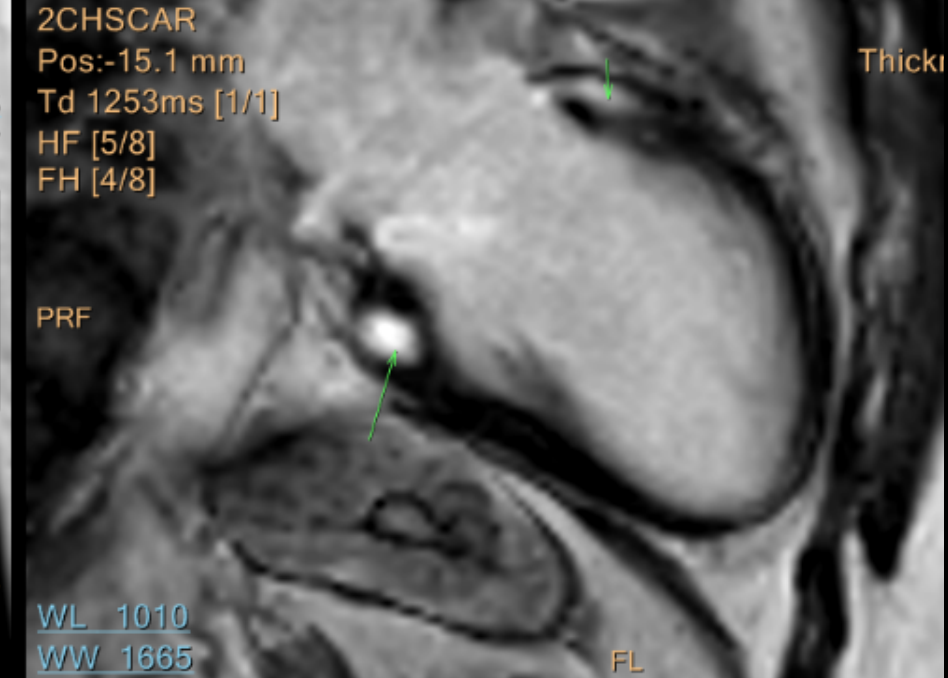

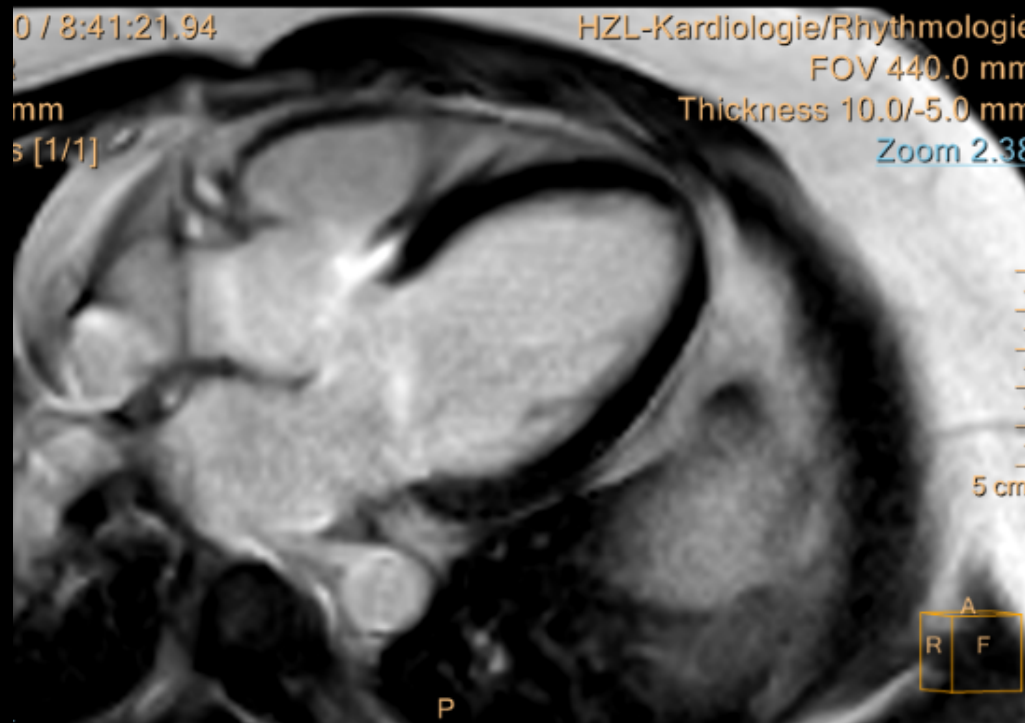

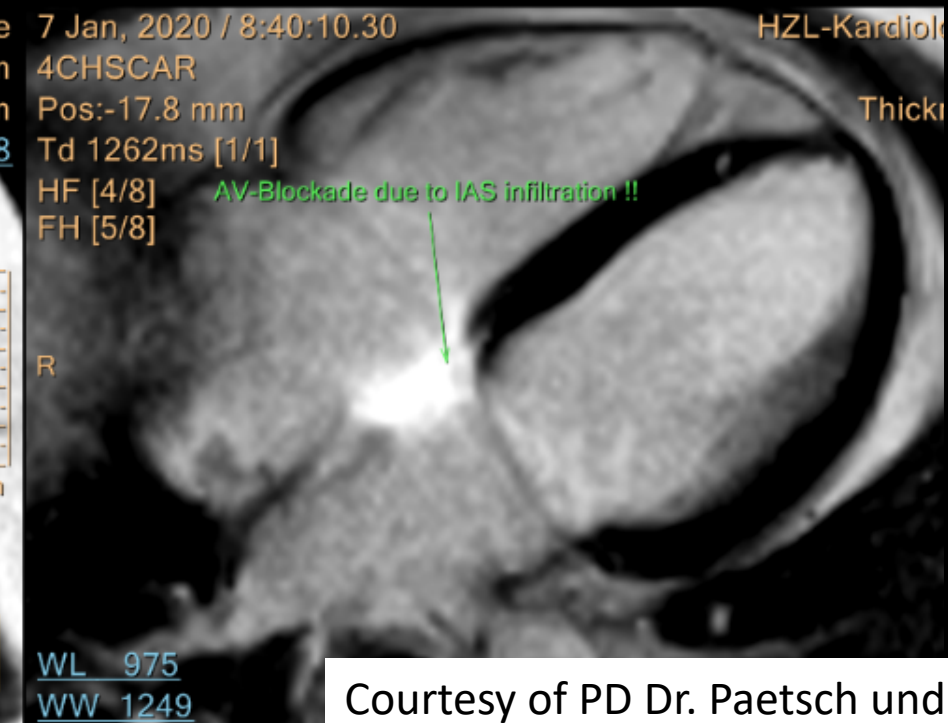

Courtesy of PD Dr. Paetsch und PD Dr. Jahnke

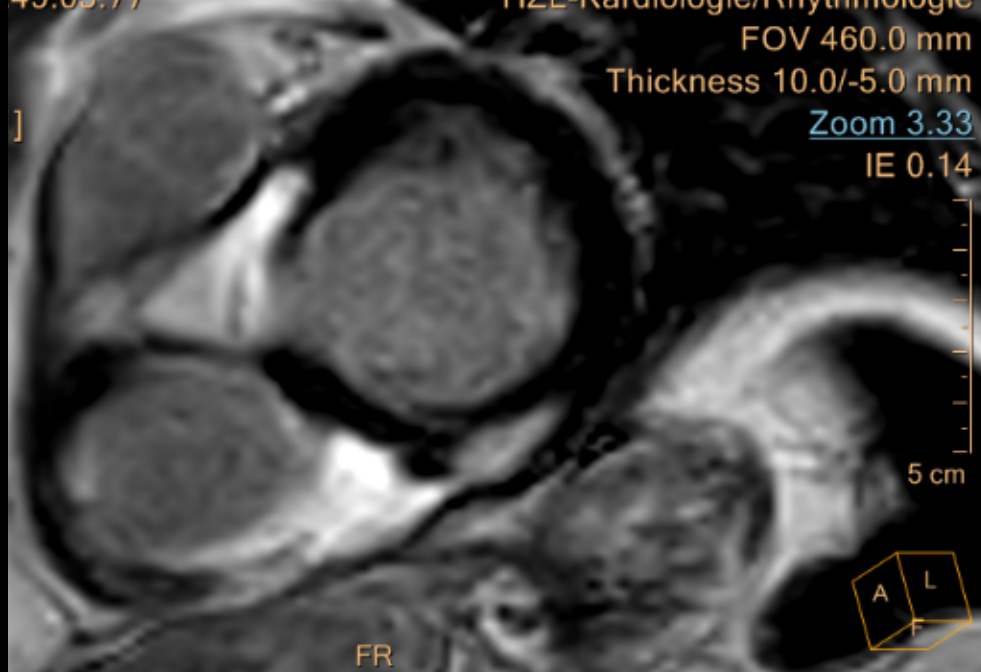

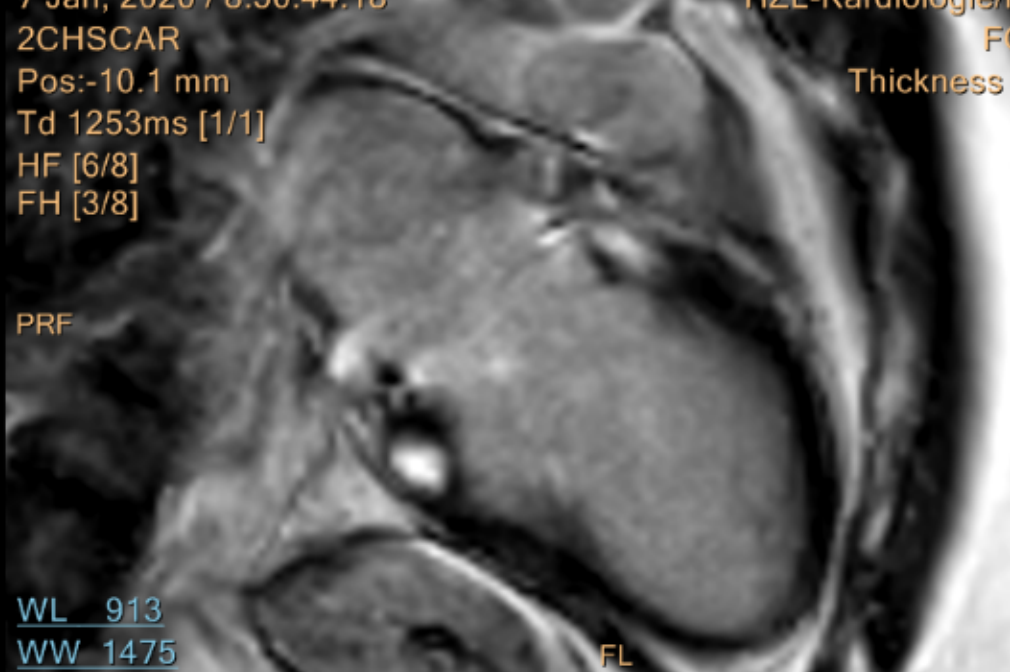

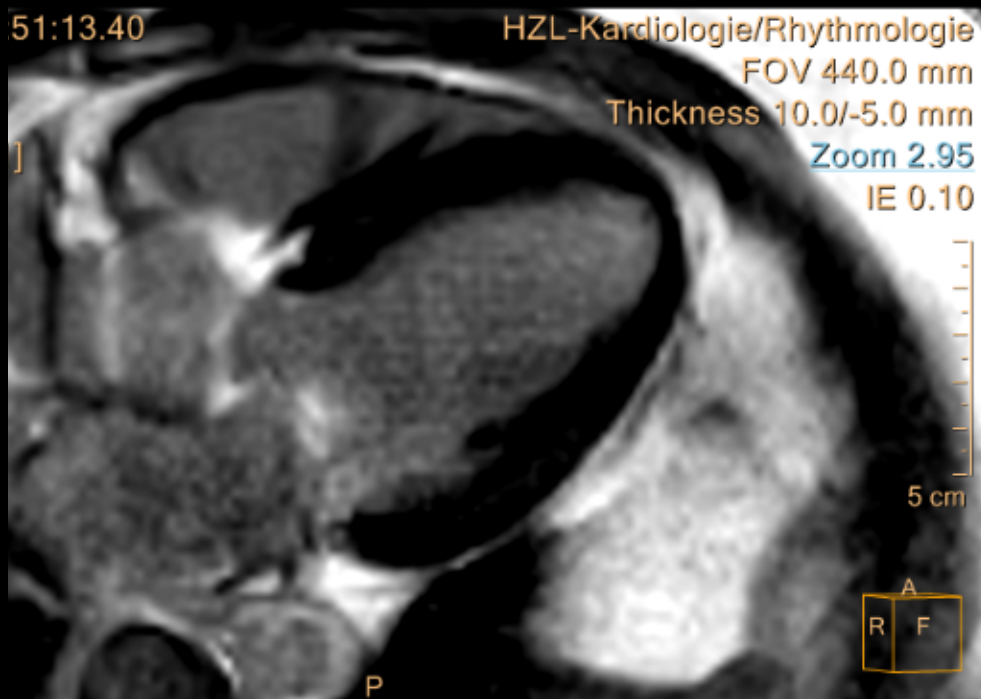

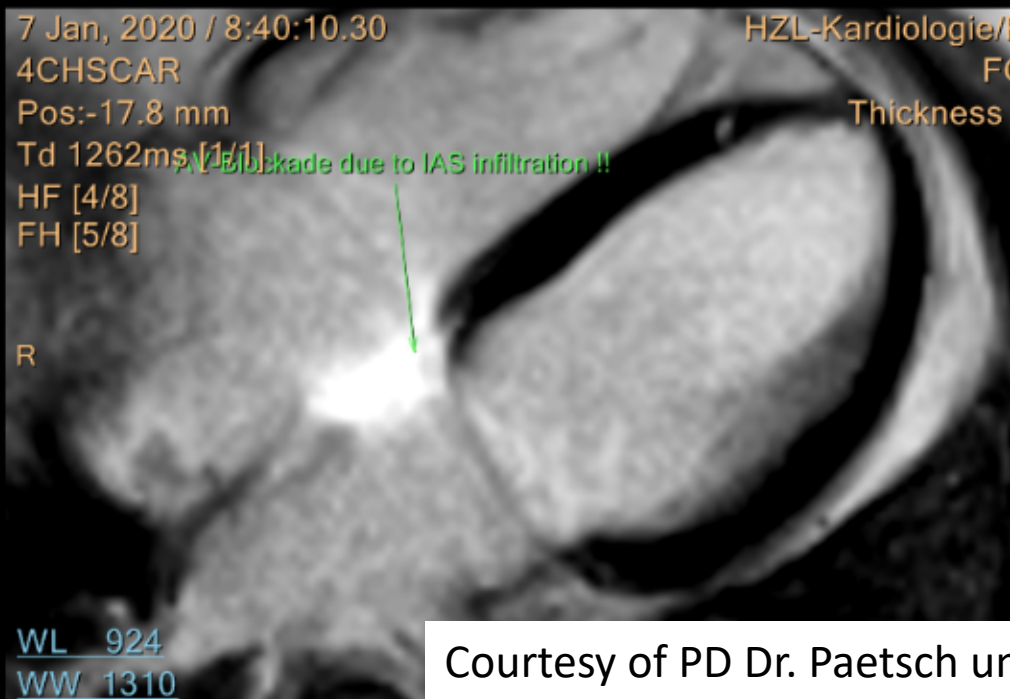

Conclusion:

- Cardiac Sarcoidosis
- Myocardial Biopsy
- PET Scan
- Pacemaker Implantation

Introduction:

- 35-year-old male patient
- Frequent palpitation
- Atrial Fibrillation
- Referred for catheter ablation









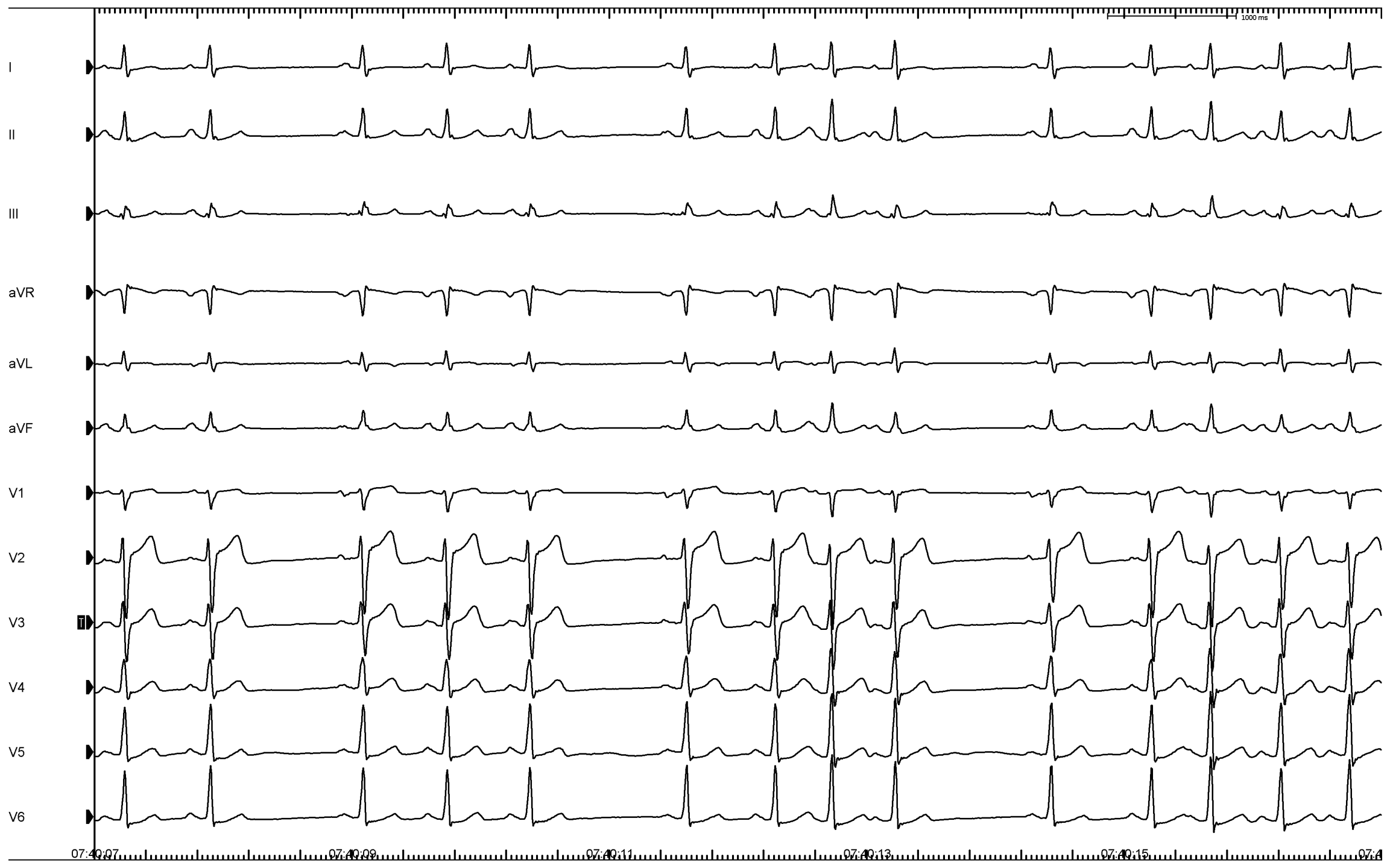

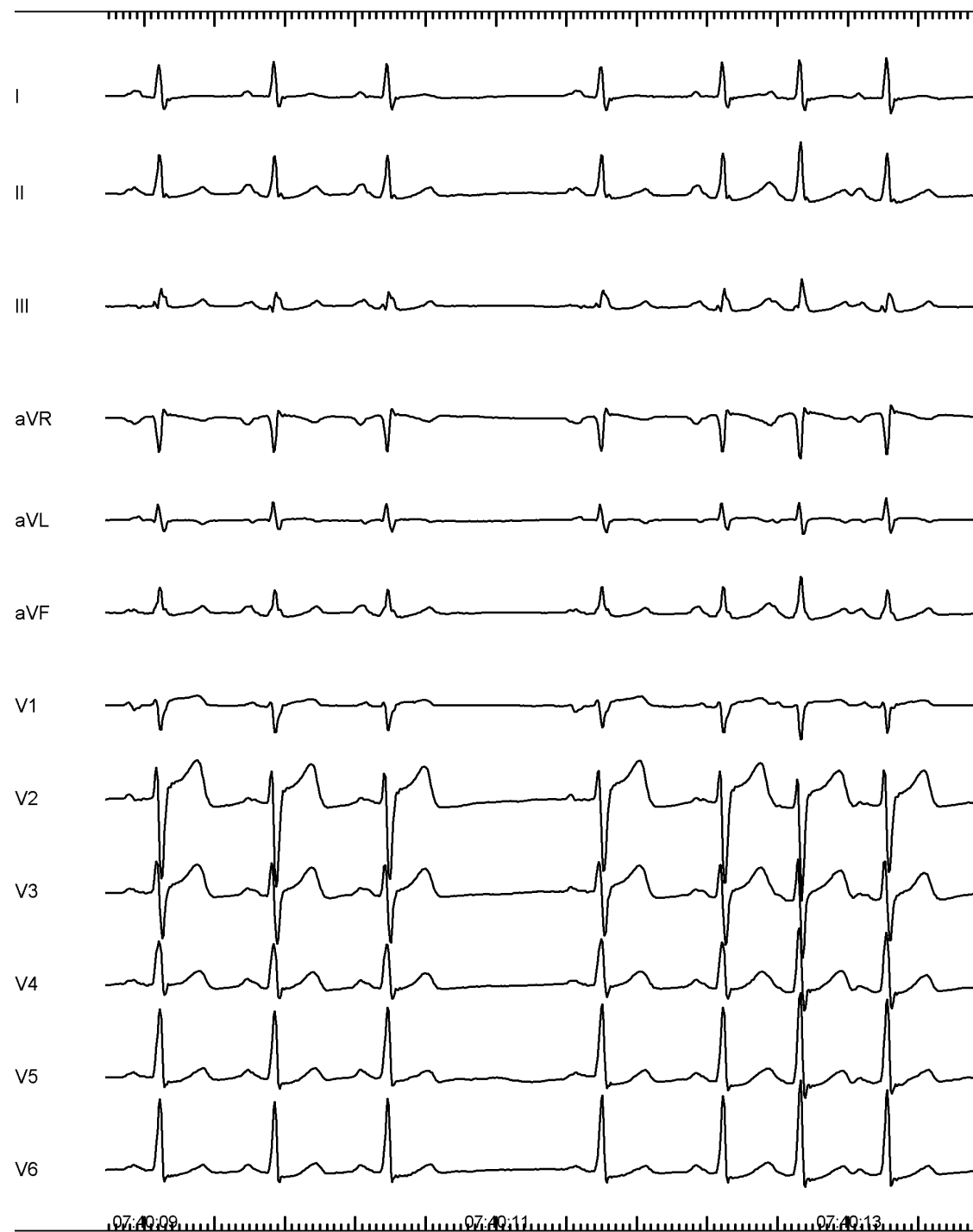

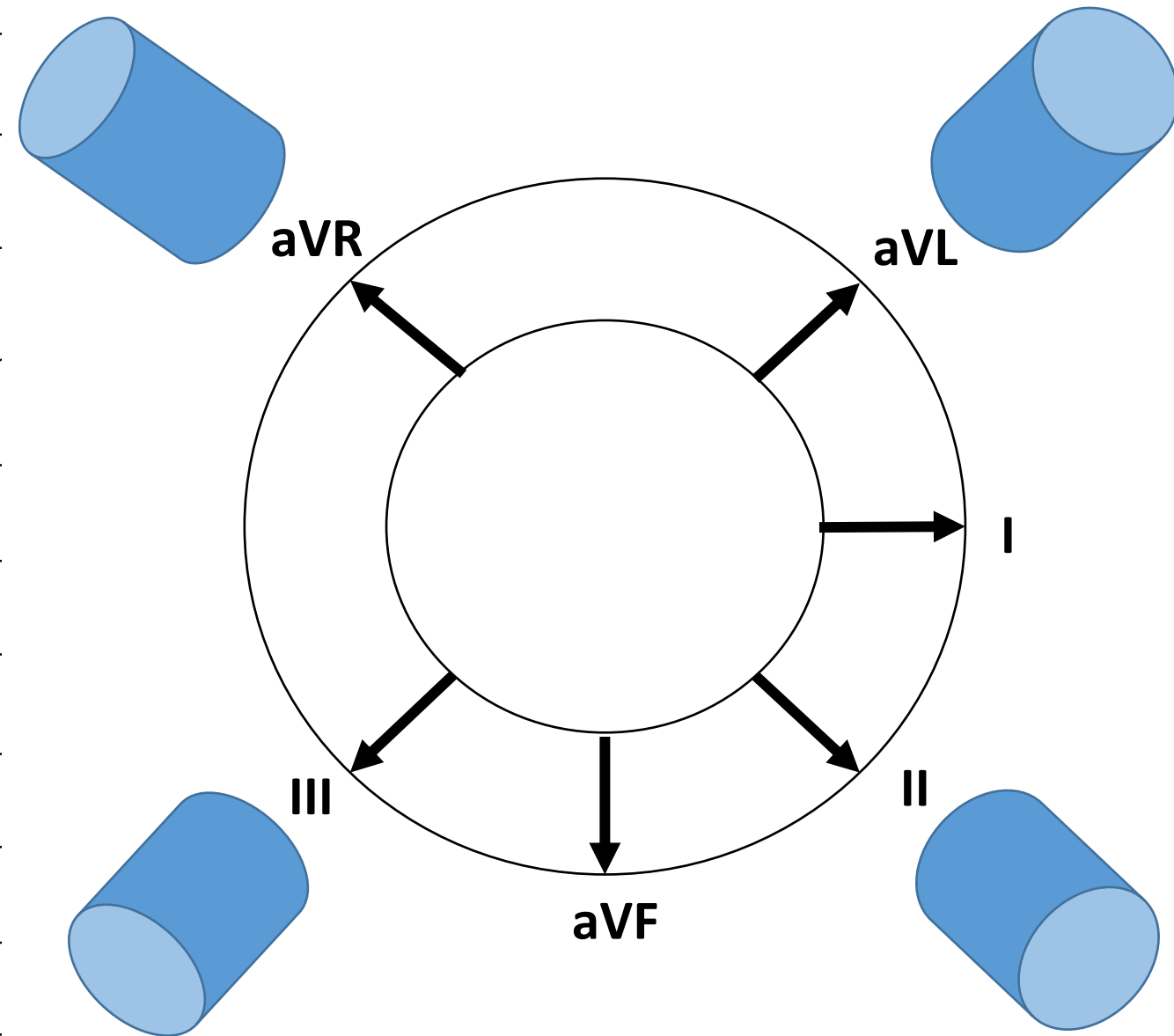

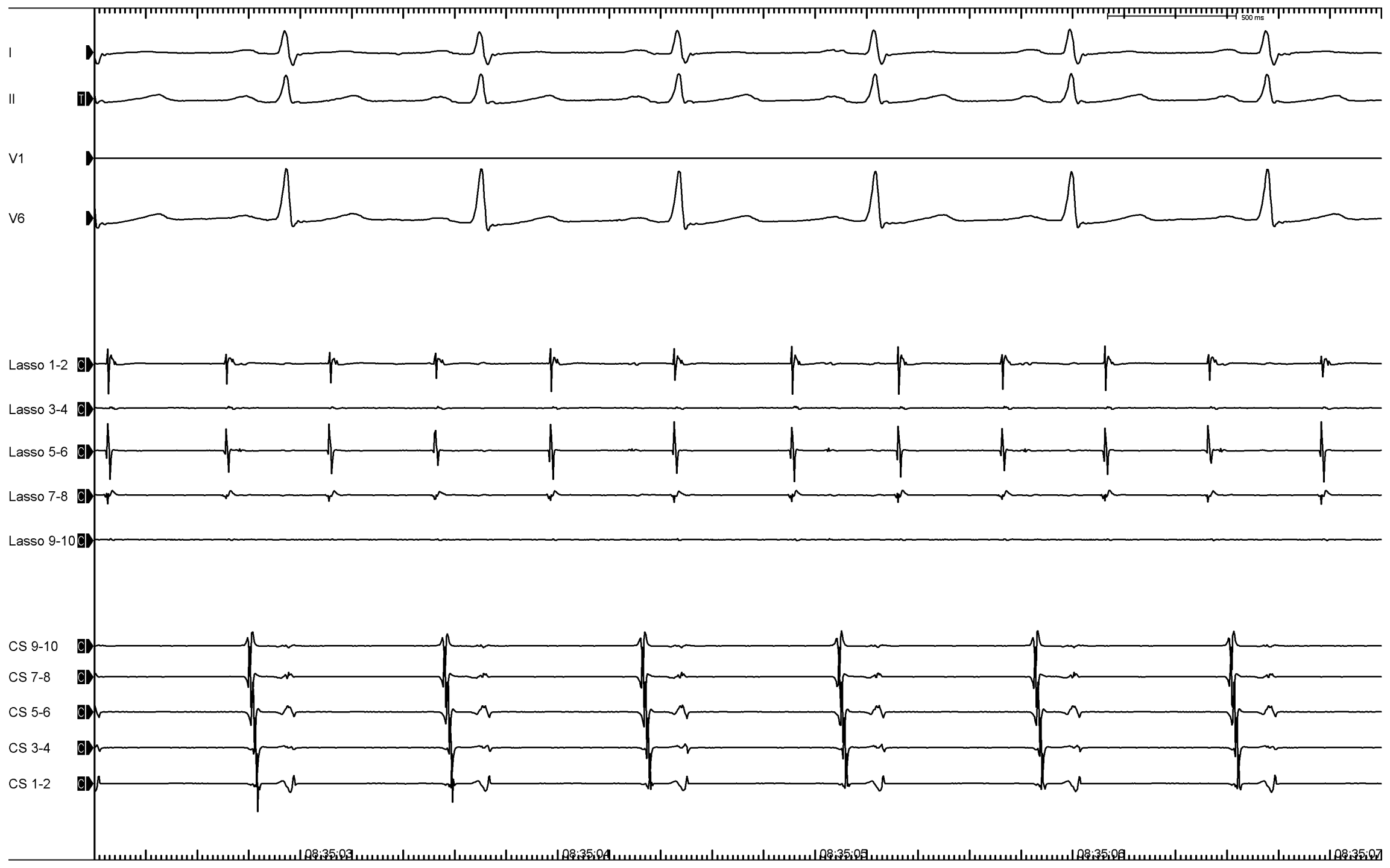

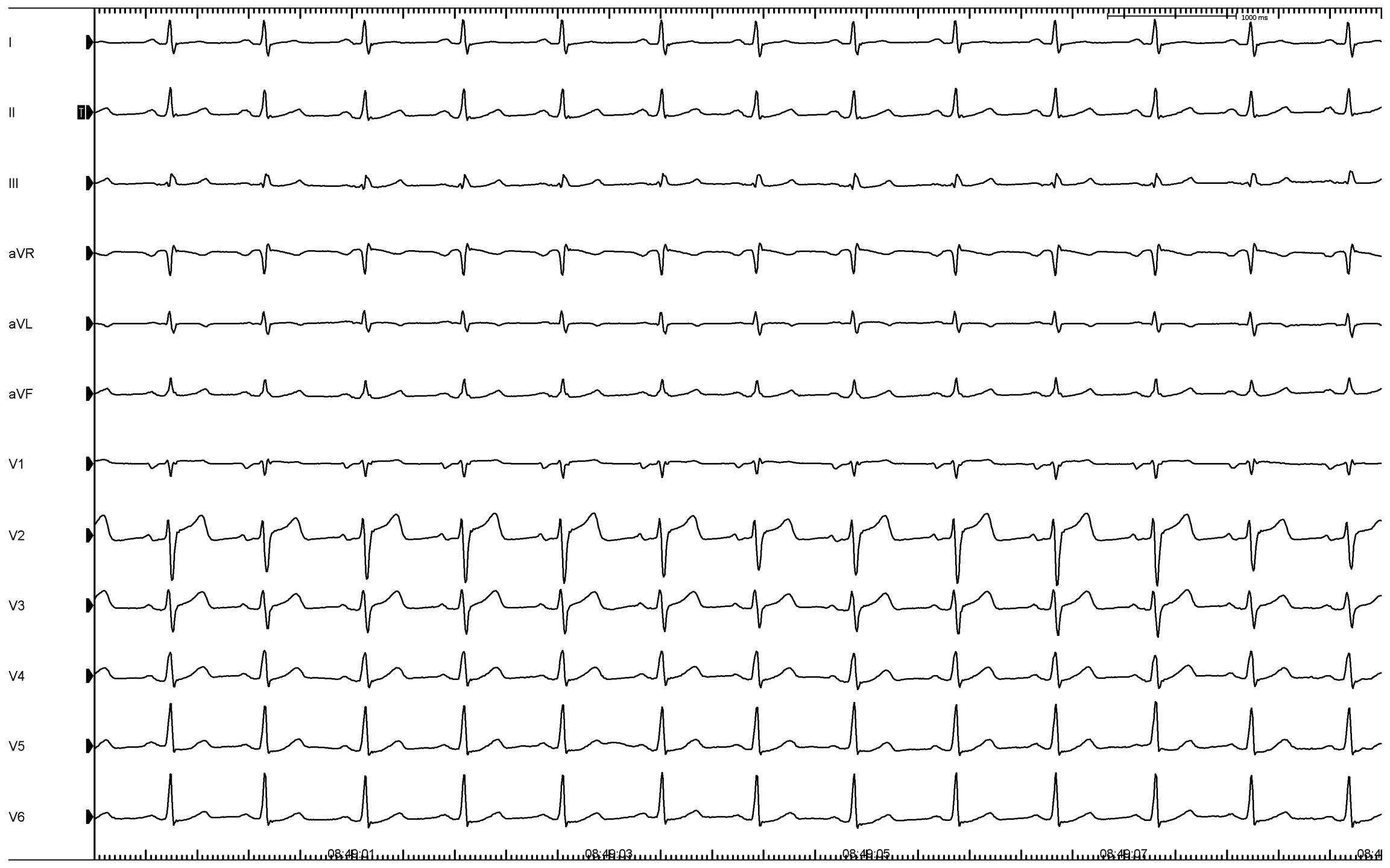

Conclusion:

- Atrial tachycardia from RSPV
- Sleep Apnoea Syndrome
- SAS-Screening

Introduction:

- 85-year-old male patient
- DDD-Pacemaker.
- Therapy refractory AF and AT
- Admitted for AV-Node Ablation

Baseline ECG:

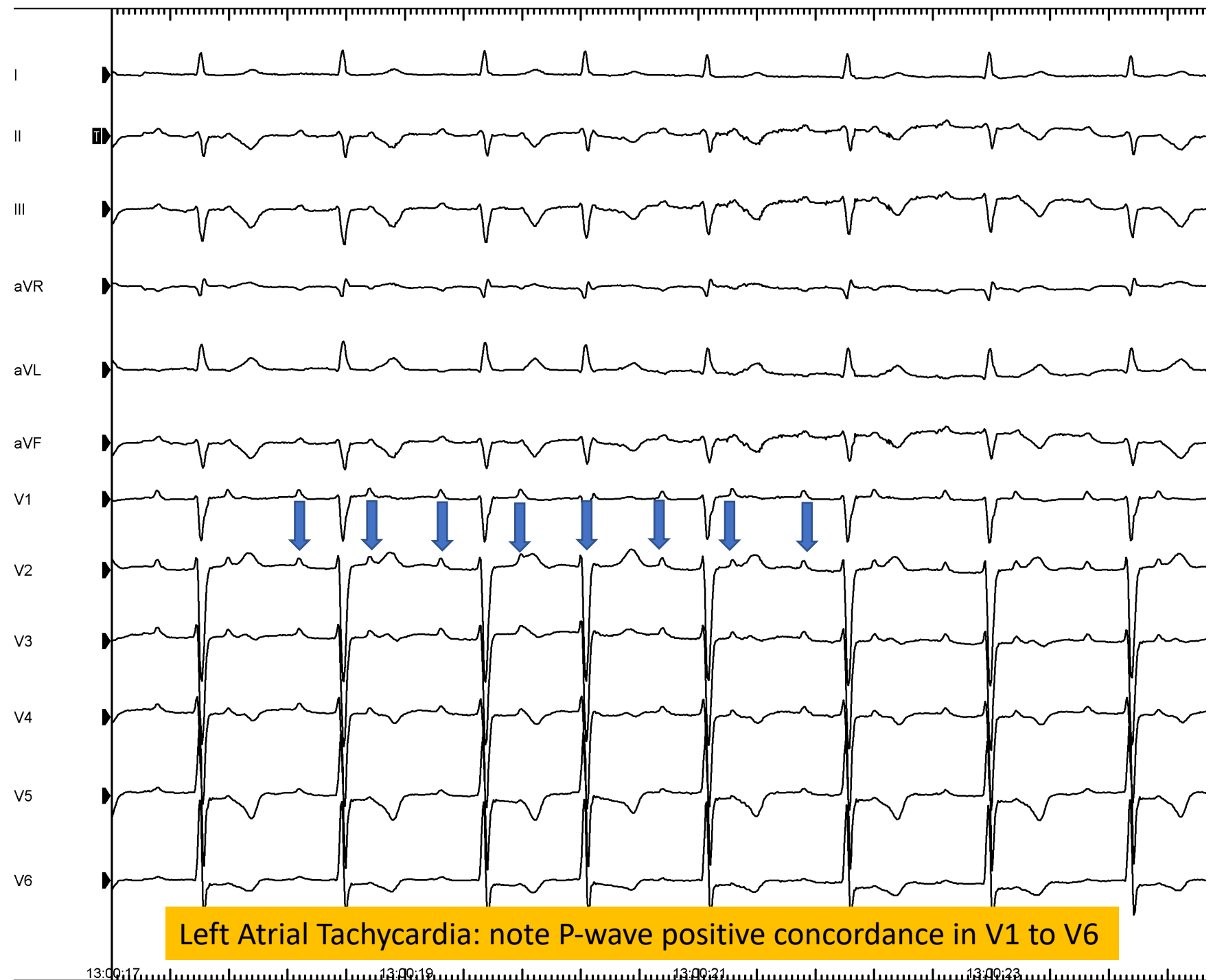

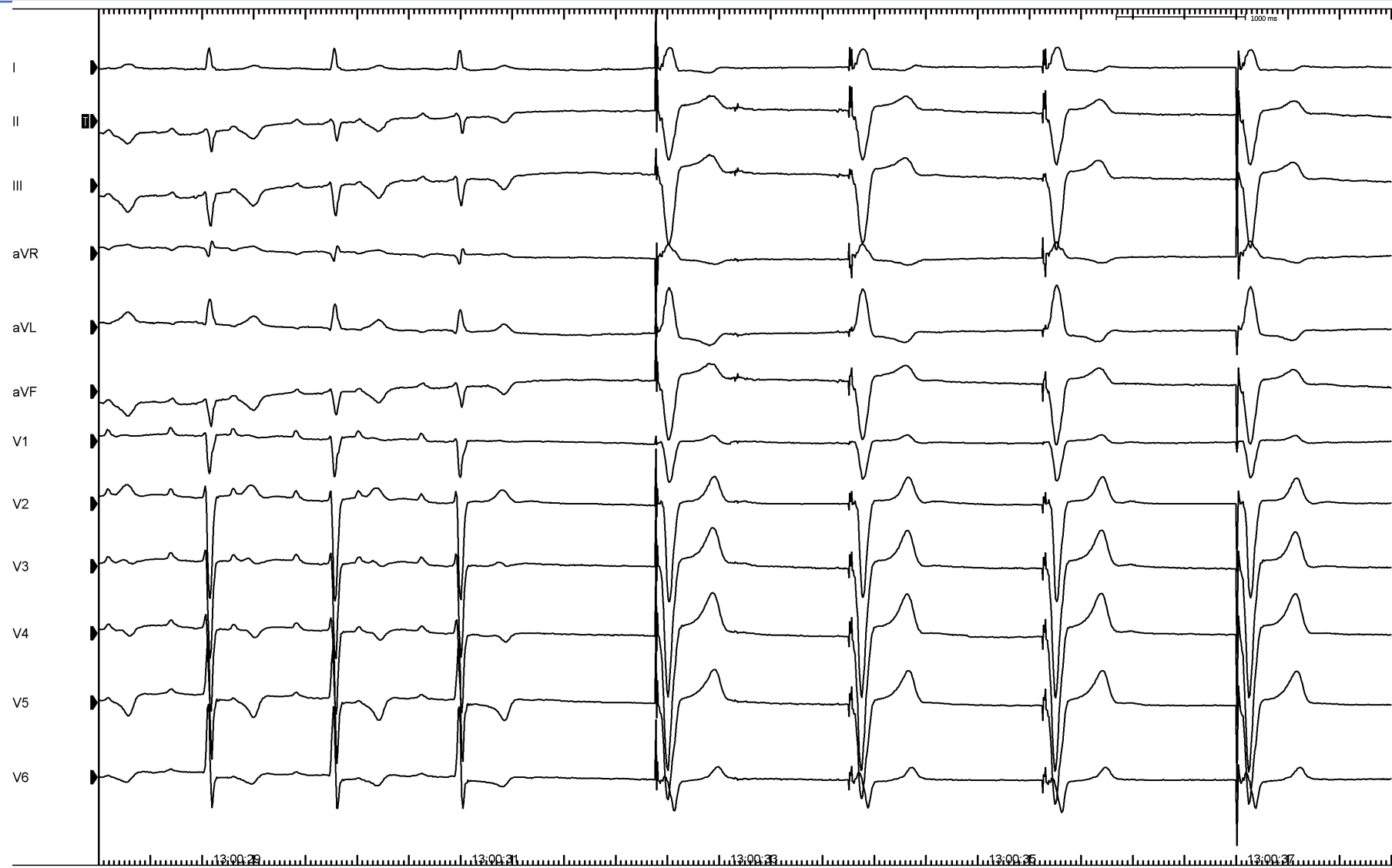

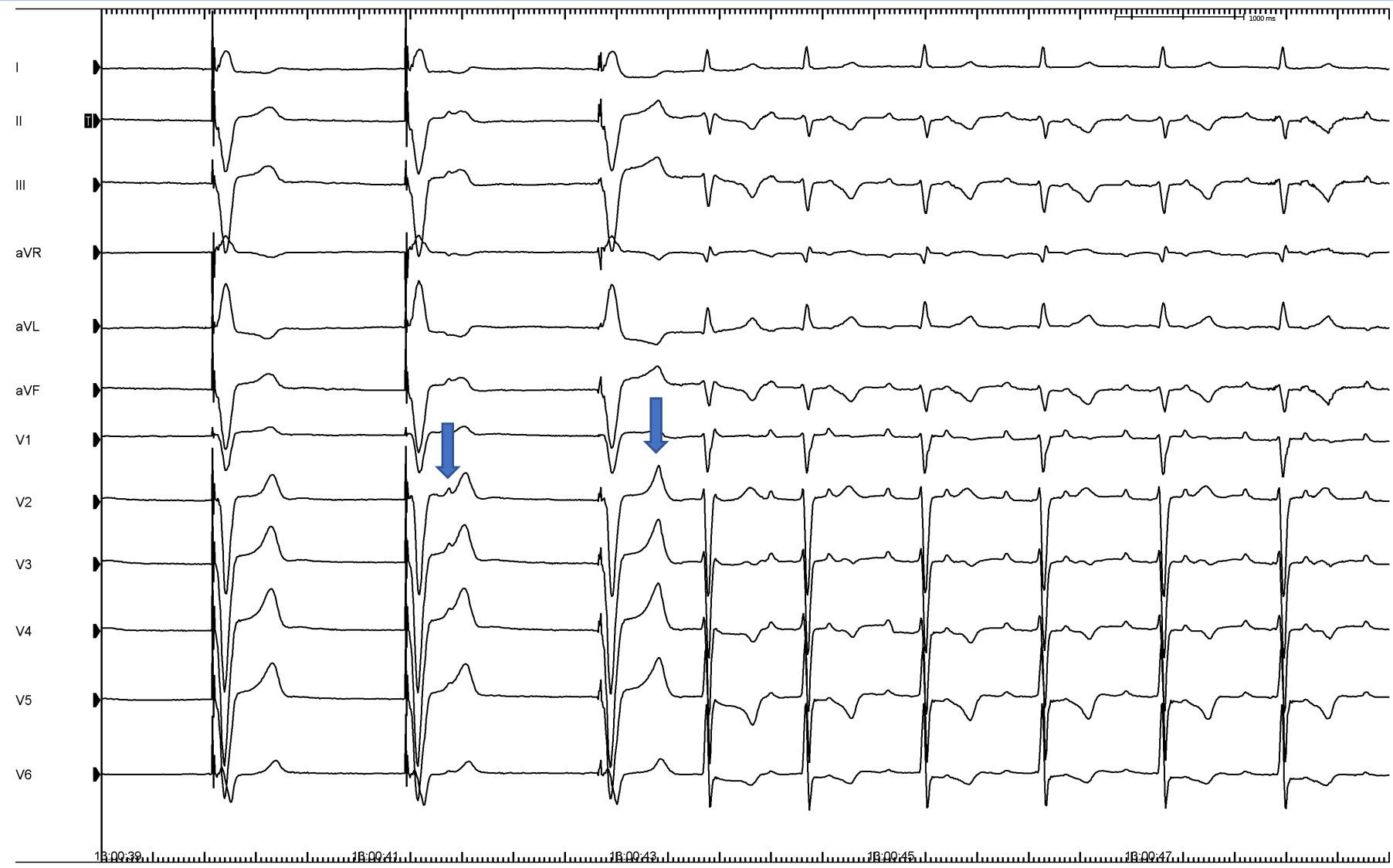

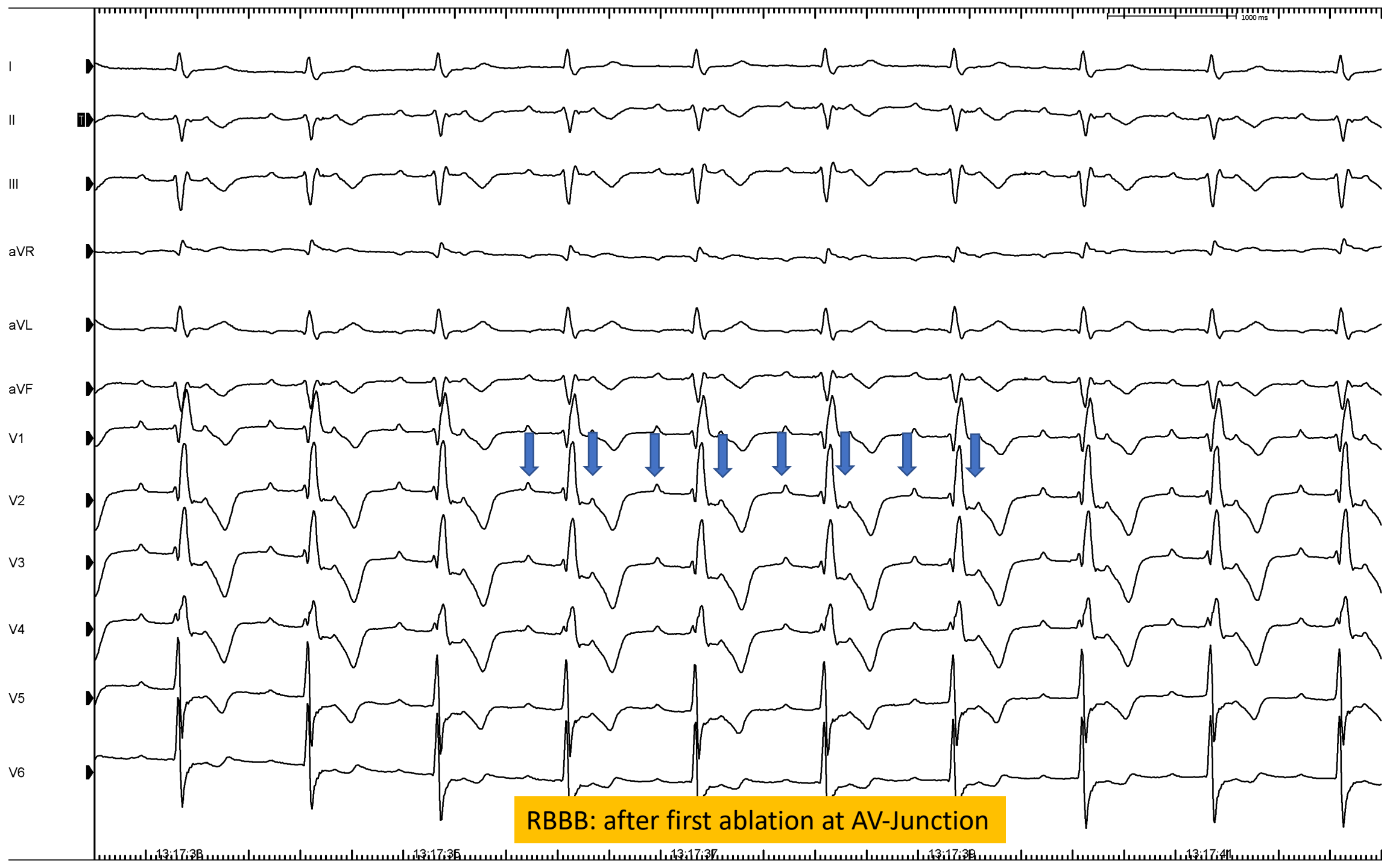

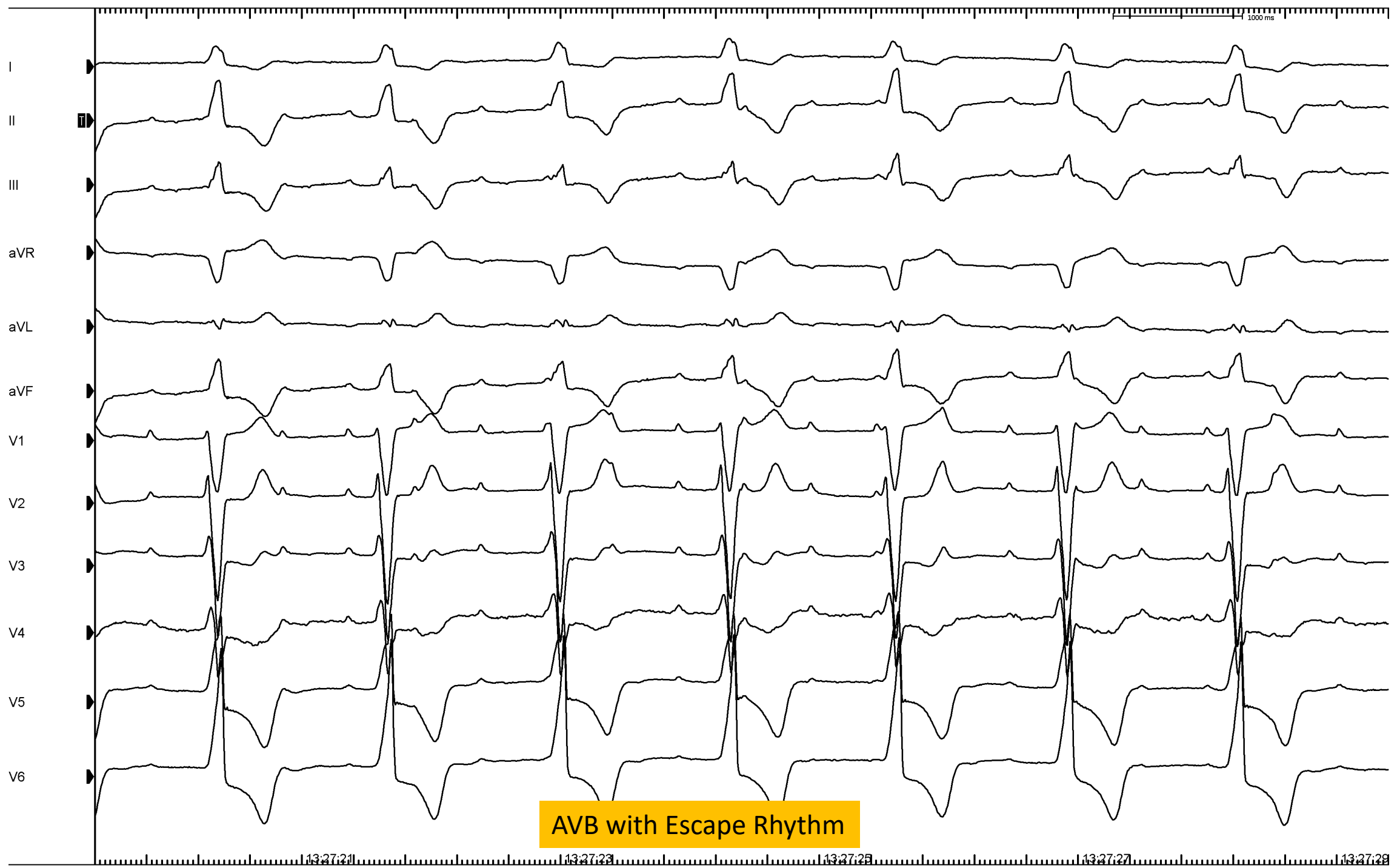

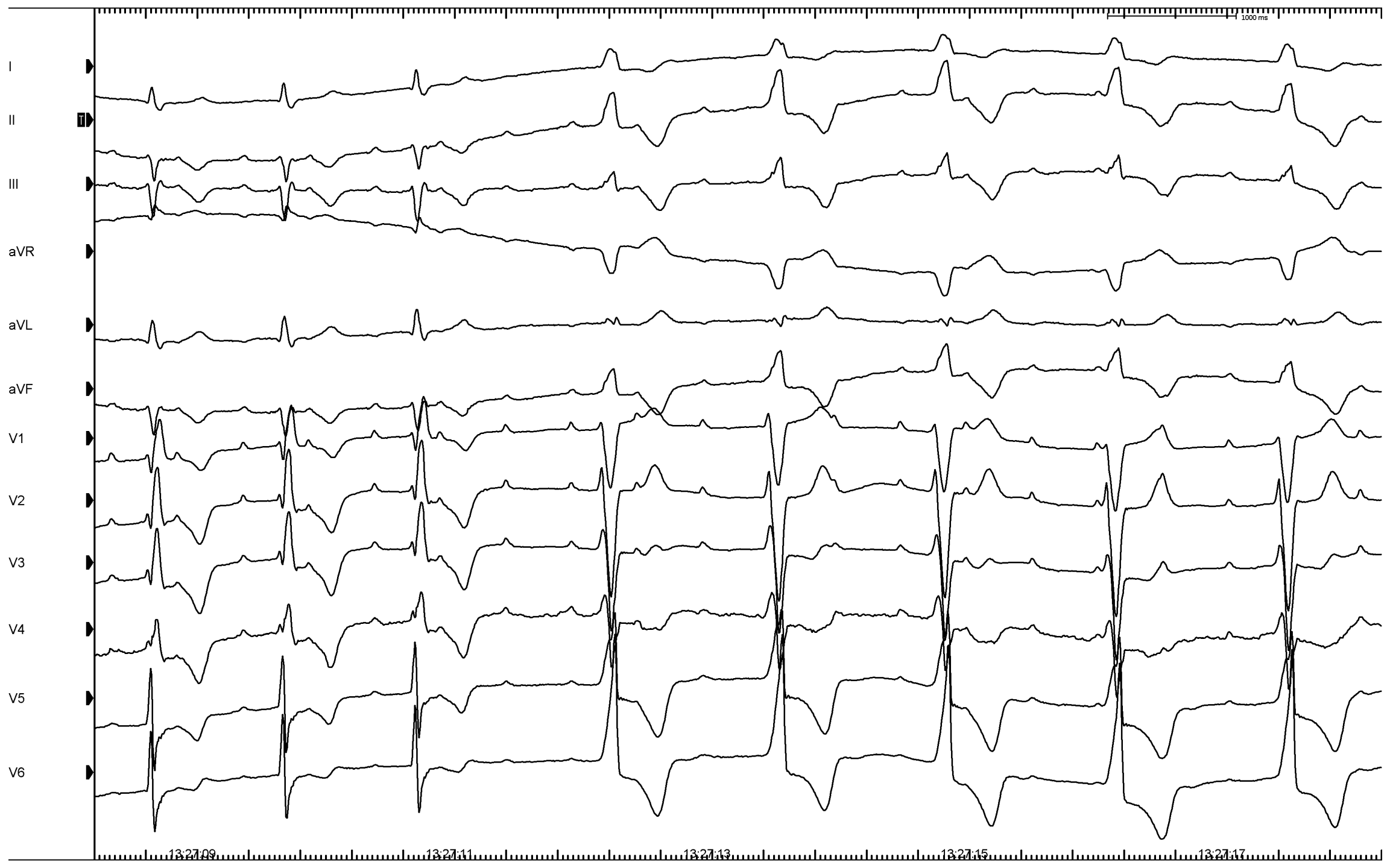

Abl:AUS

1000 ms

I

II

III

aVR

aVL

aVF

V1

V2

V3

V4

V5

V6

13:28:03

13:28:05

13:28:07

13:28:09

13:28:11

